

[illegible]

Figure 2

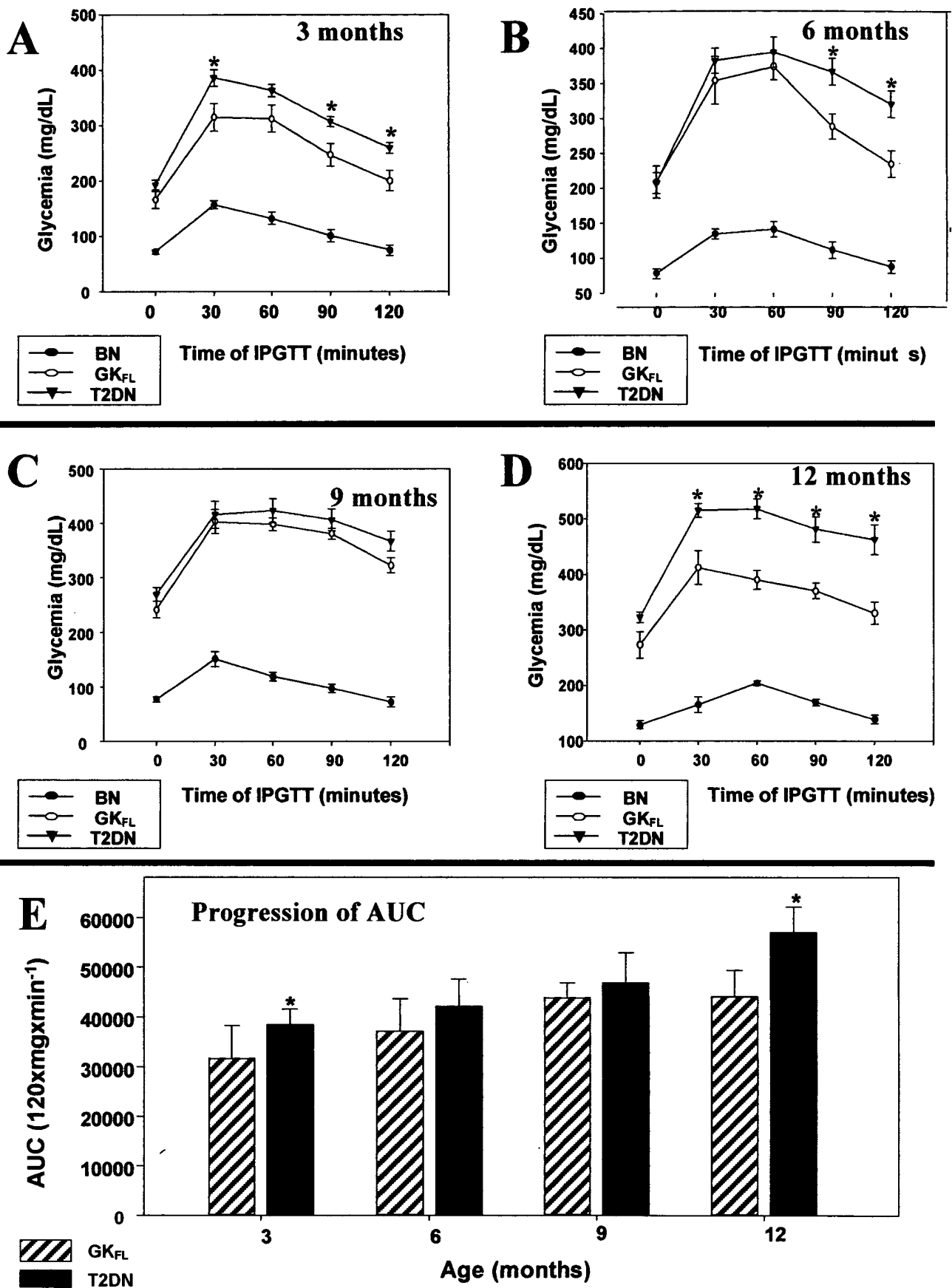

Figure 3

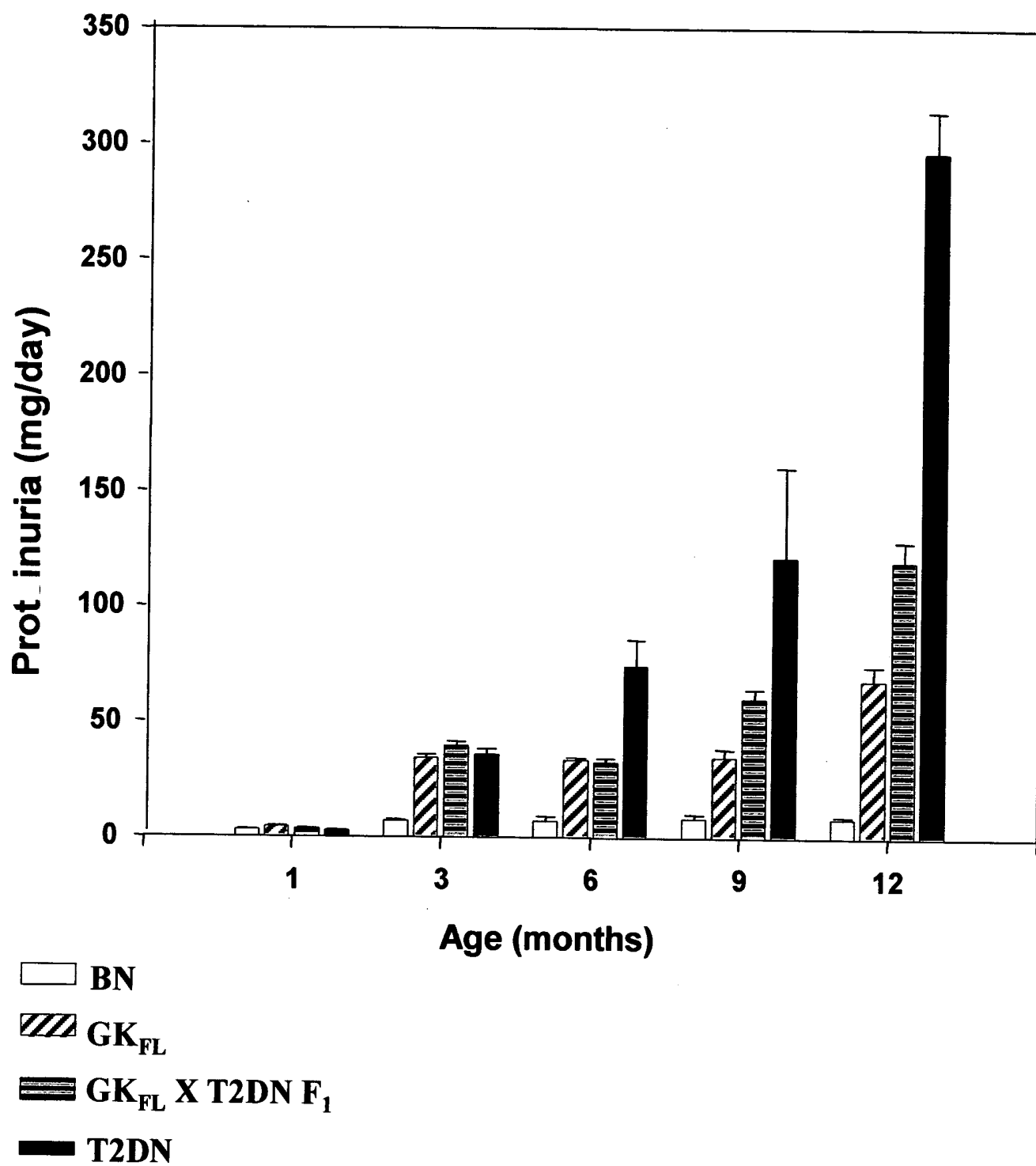

Figure 4

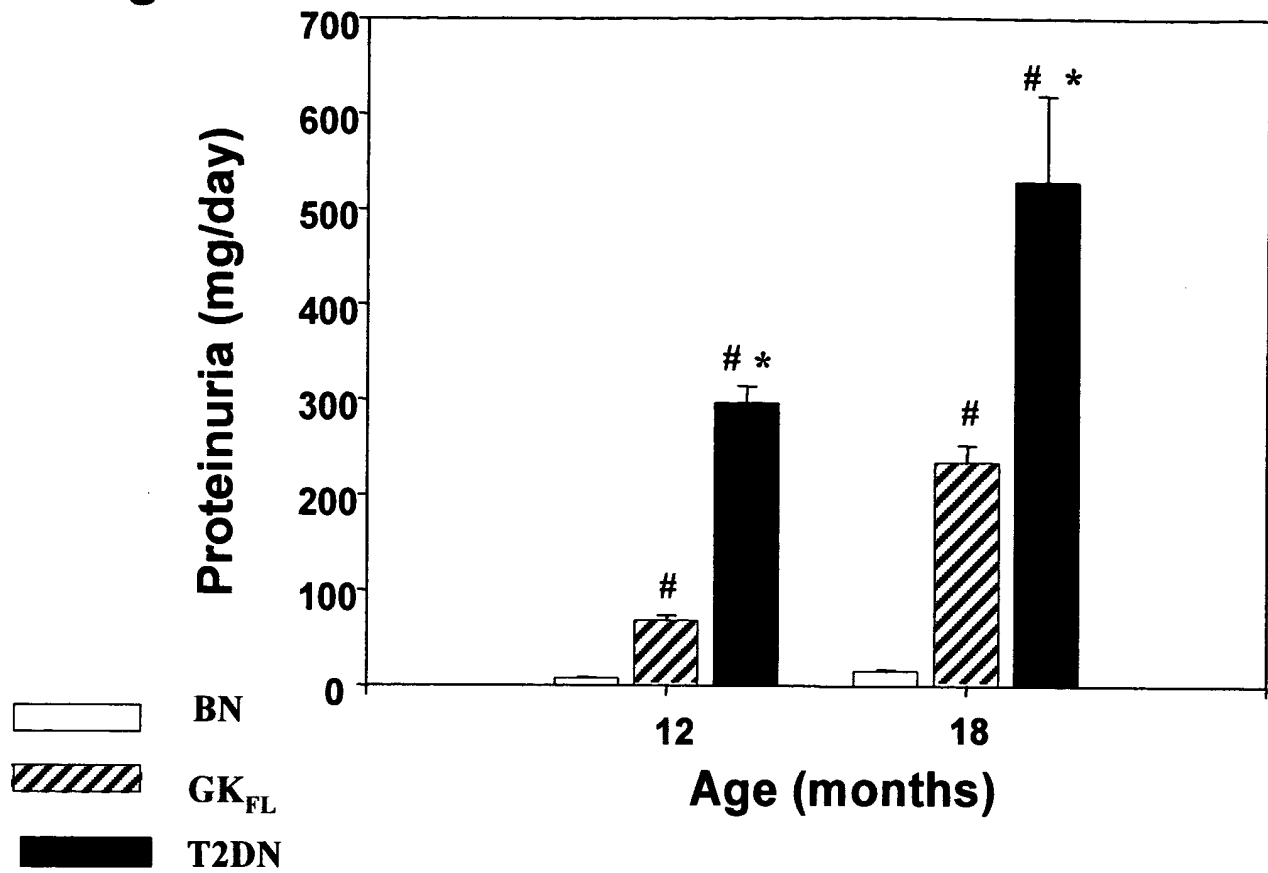

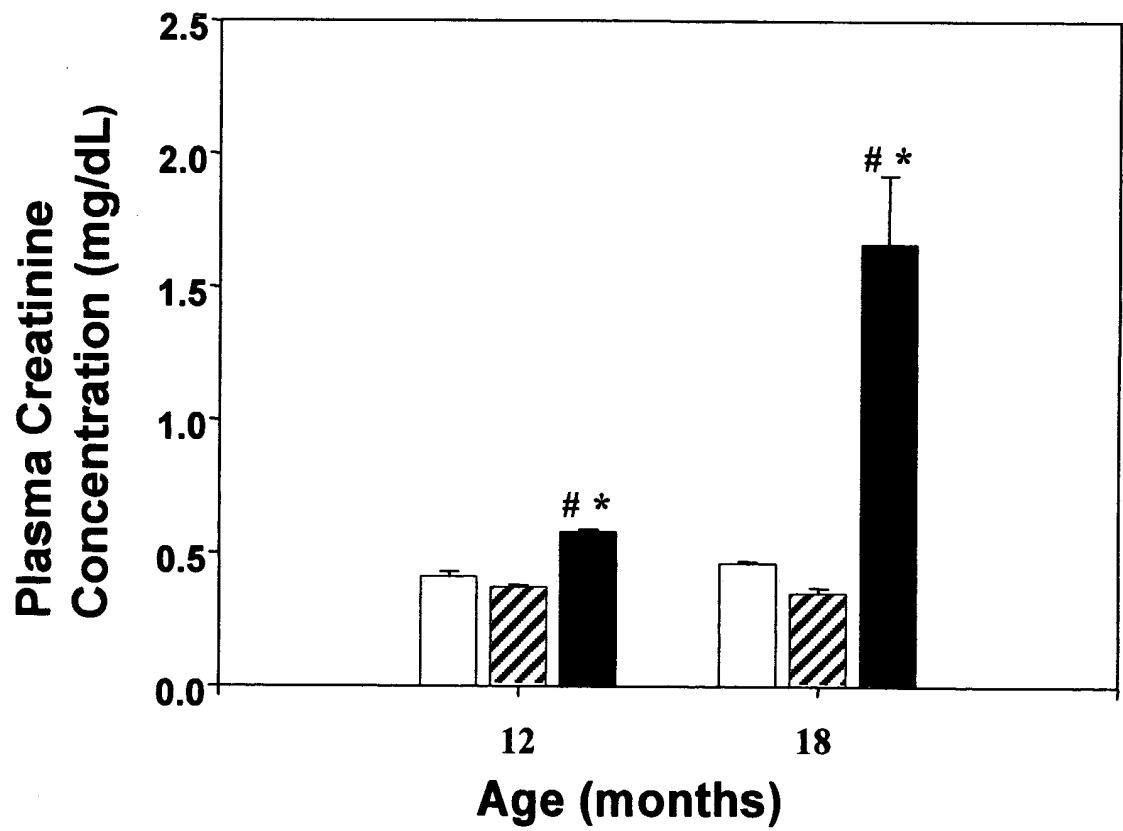

Figure 5

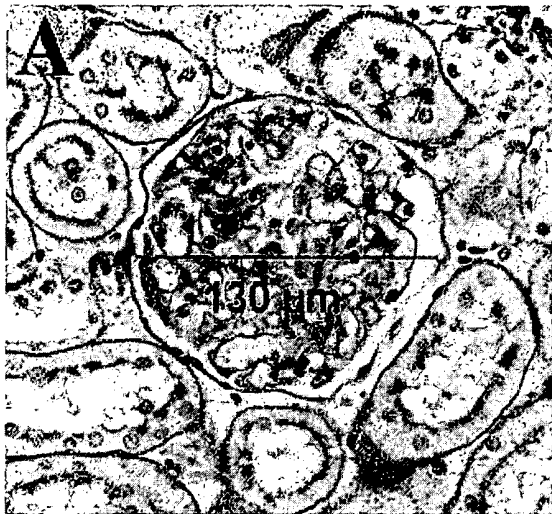

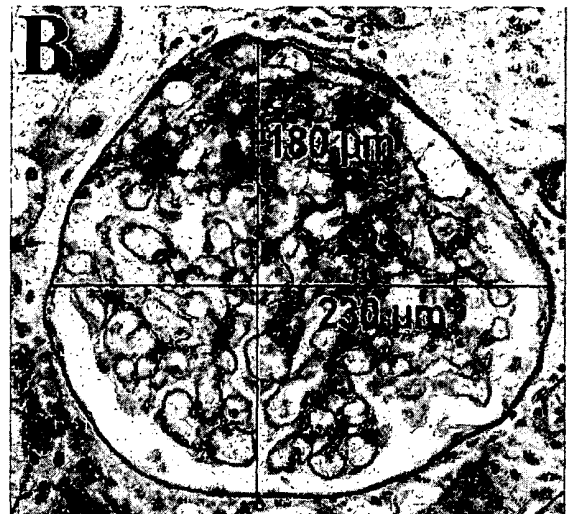

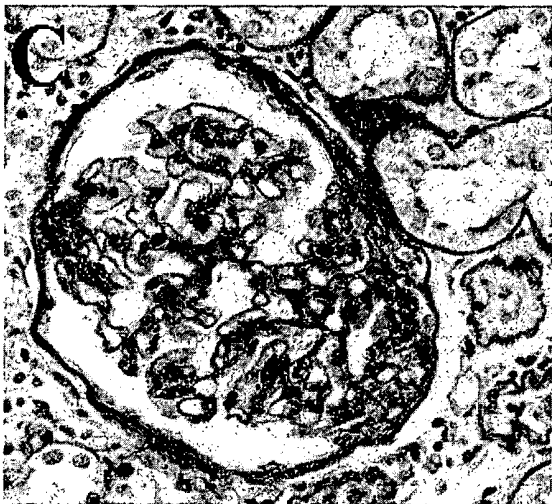

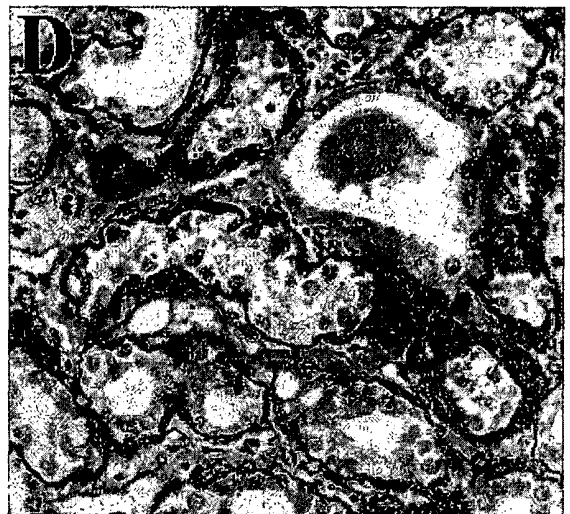

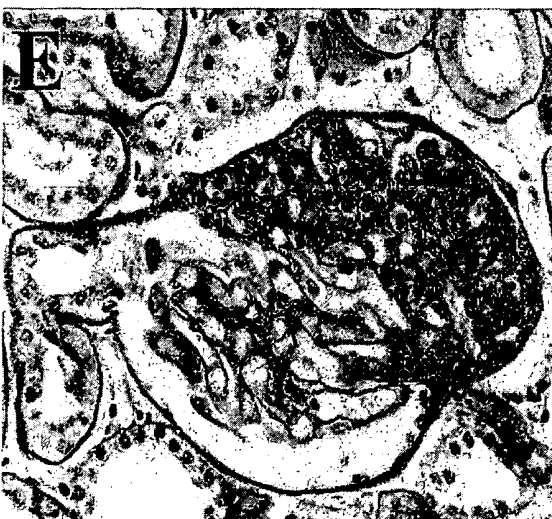

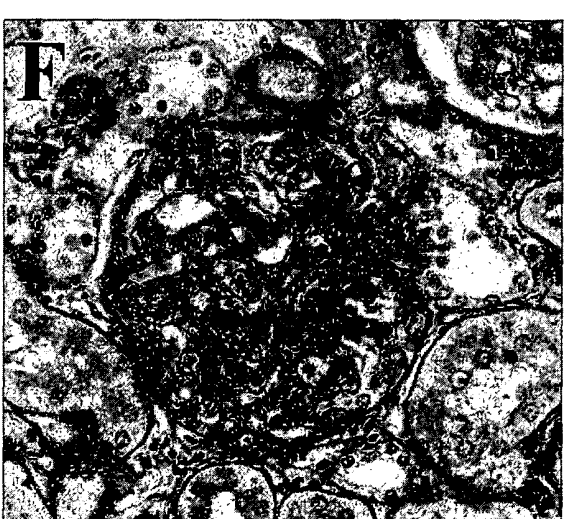

Figure 6

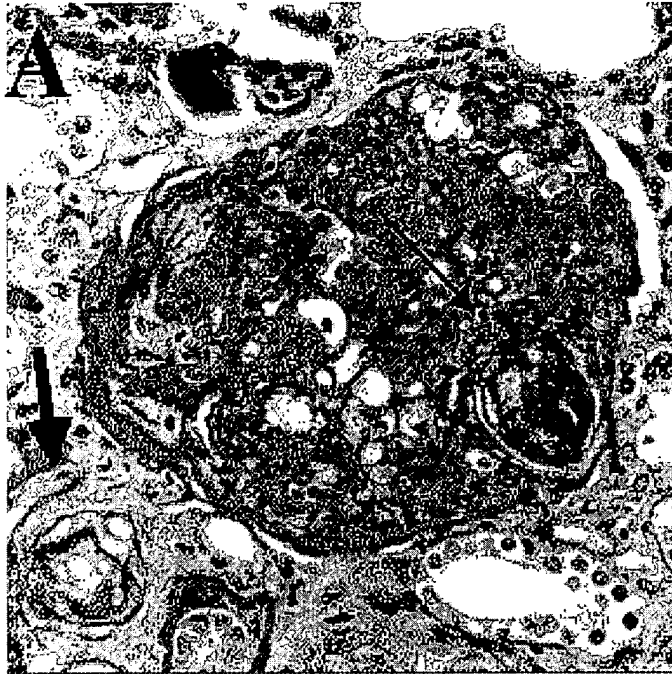

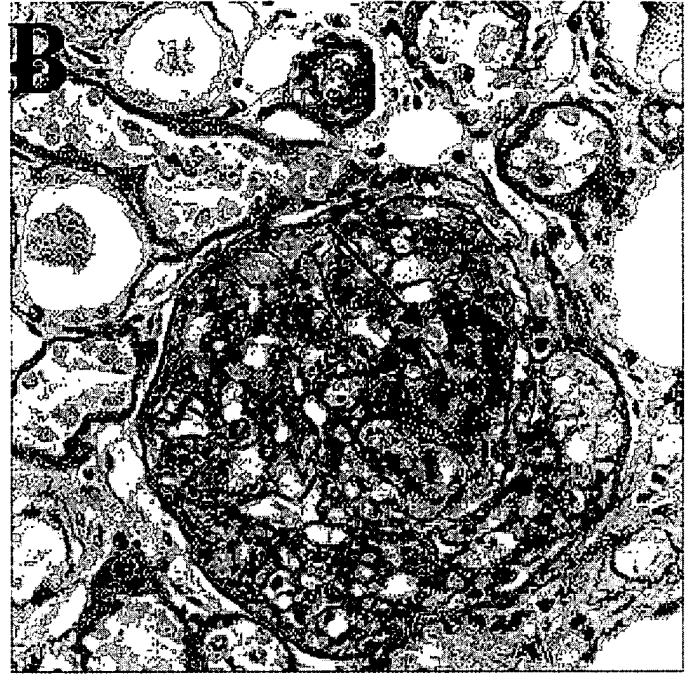

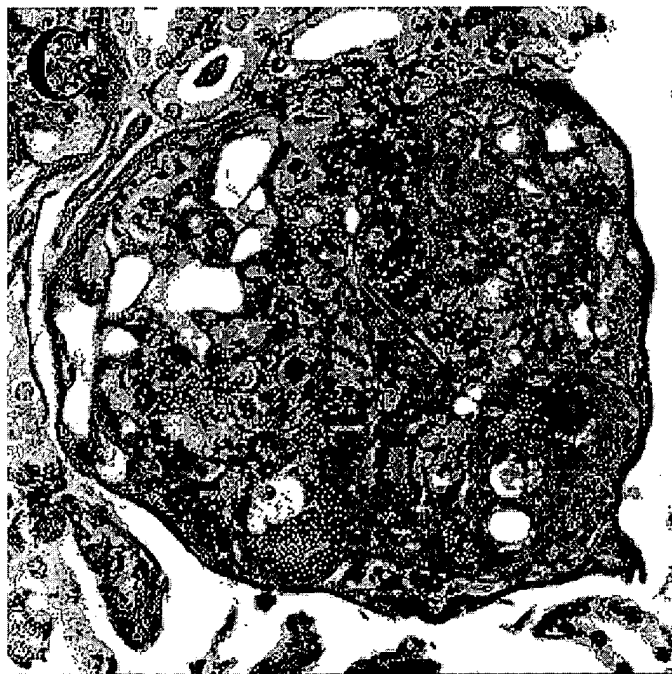

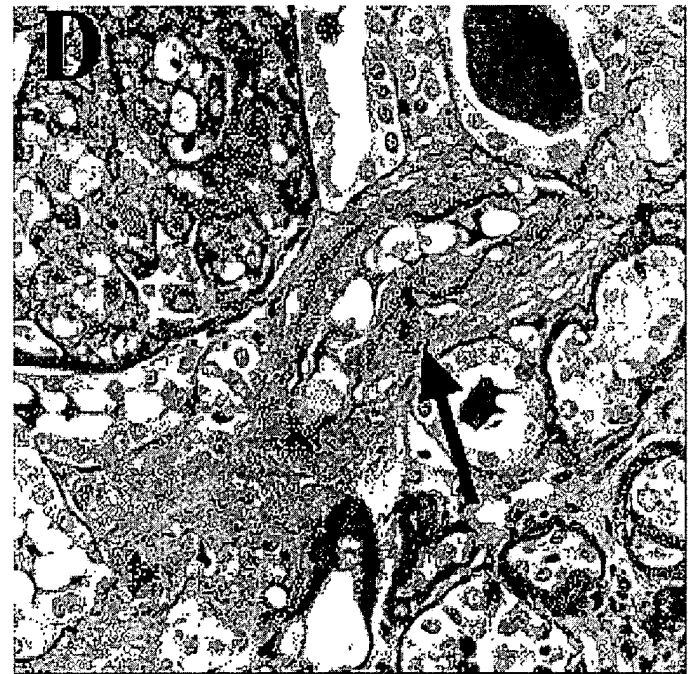

Figure 7: Kimmelsteil-Wilson Lesion in the Glomerulus of a 18 month old T2DNmimic rat.

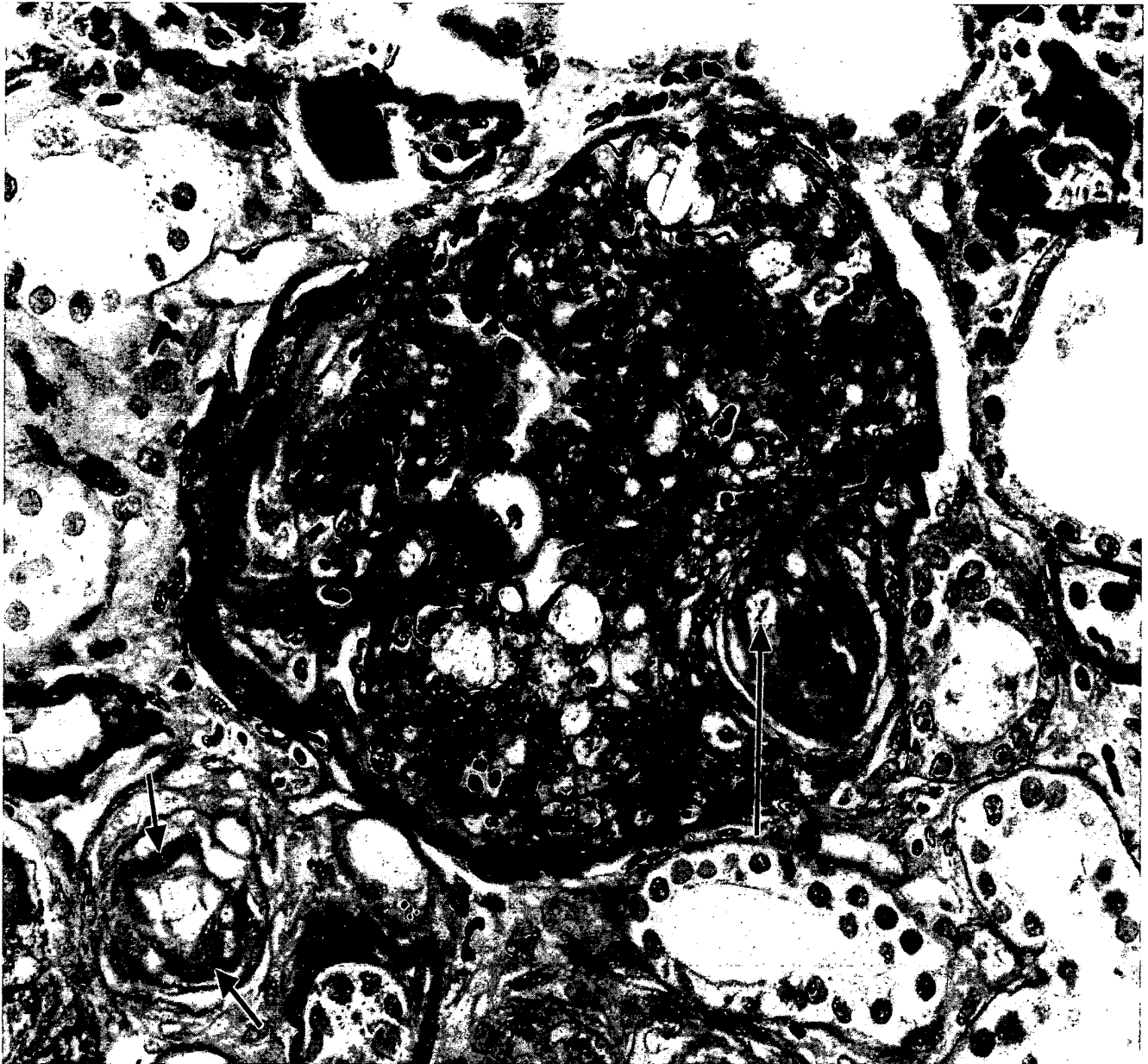

Figure 8: Lack of global glomerulosclerosis or appearance of Kimmelstein
Wilson Lesions in Glomeruli of GKFL rats

GKFL Rats 18 months



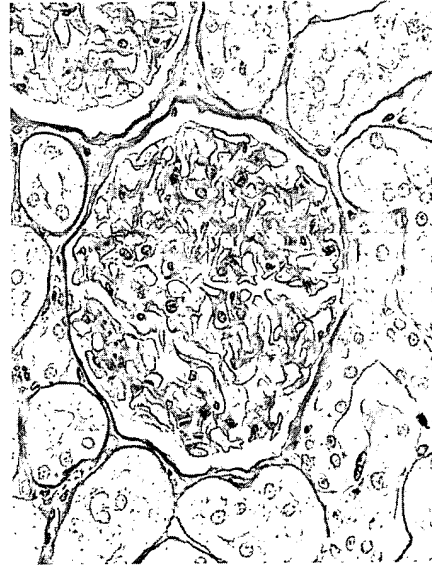

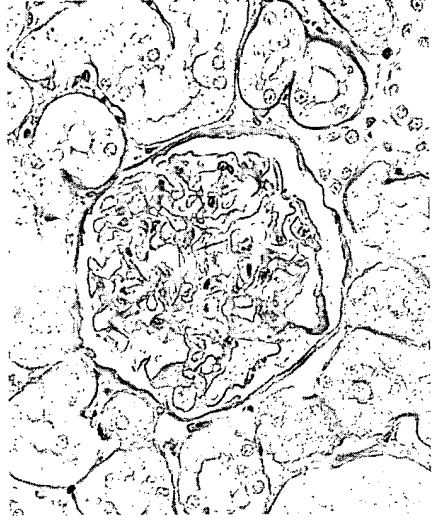

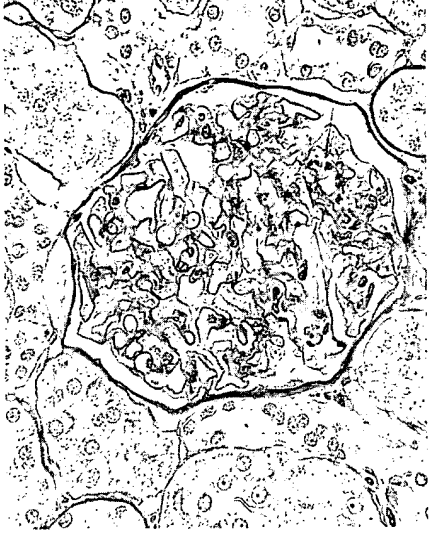

GKFL Rats 22 months

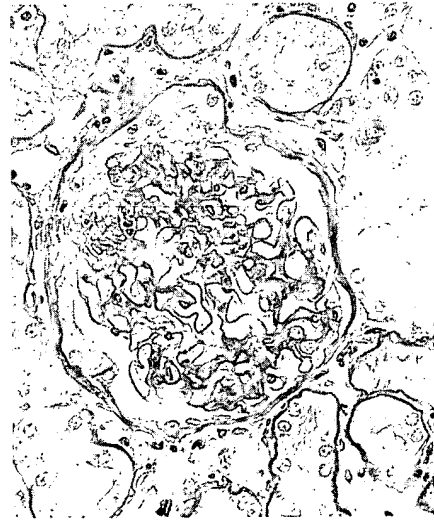

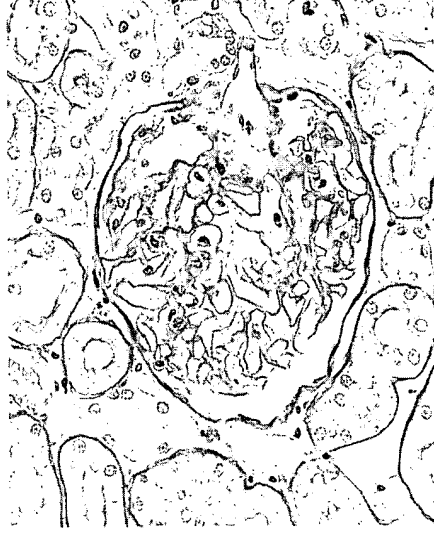

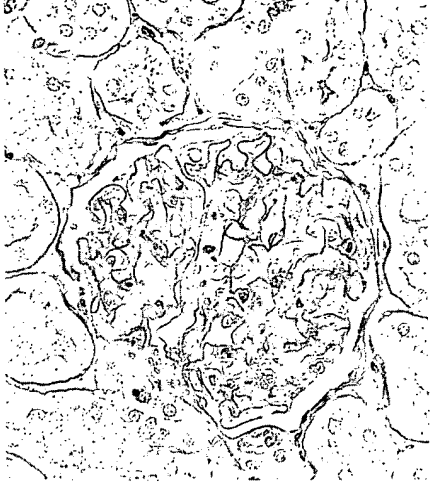

Figure 9

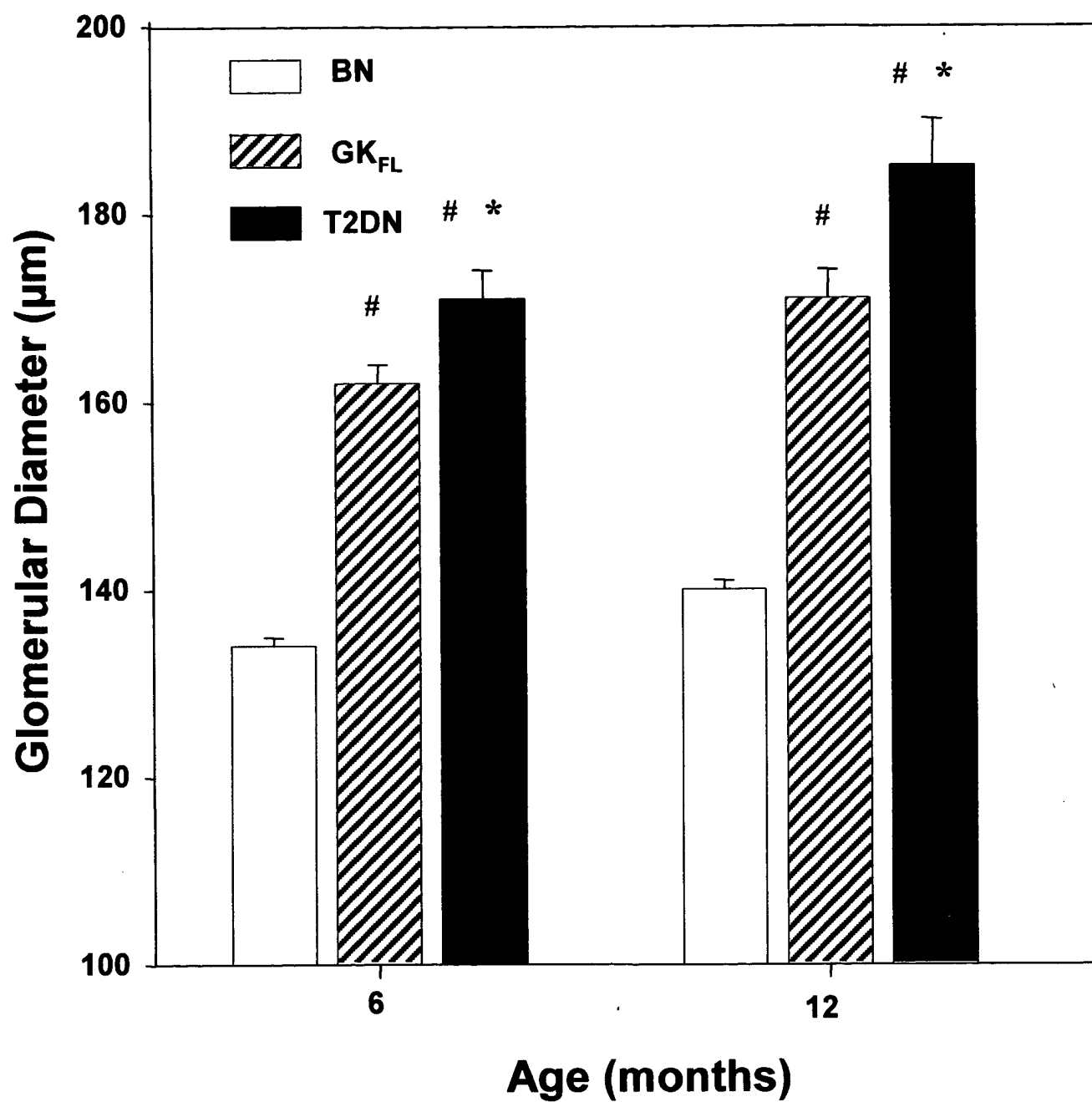

Figure 10

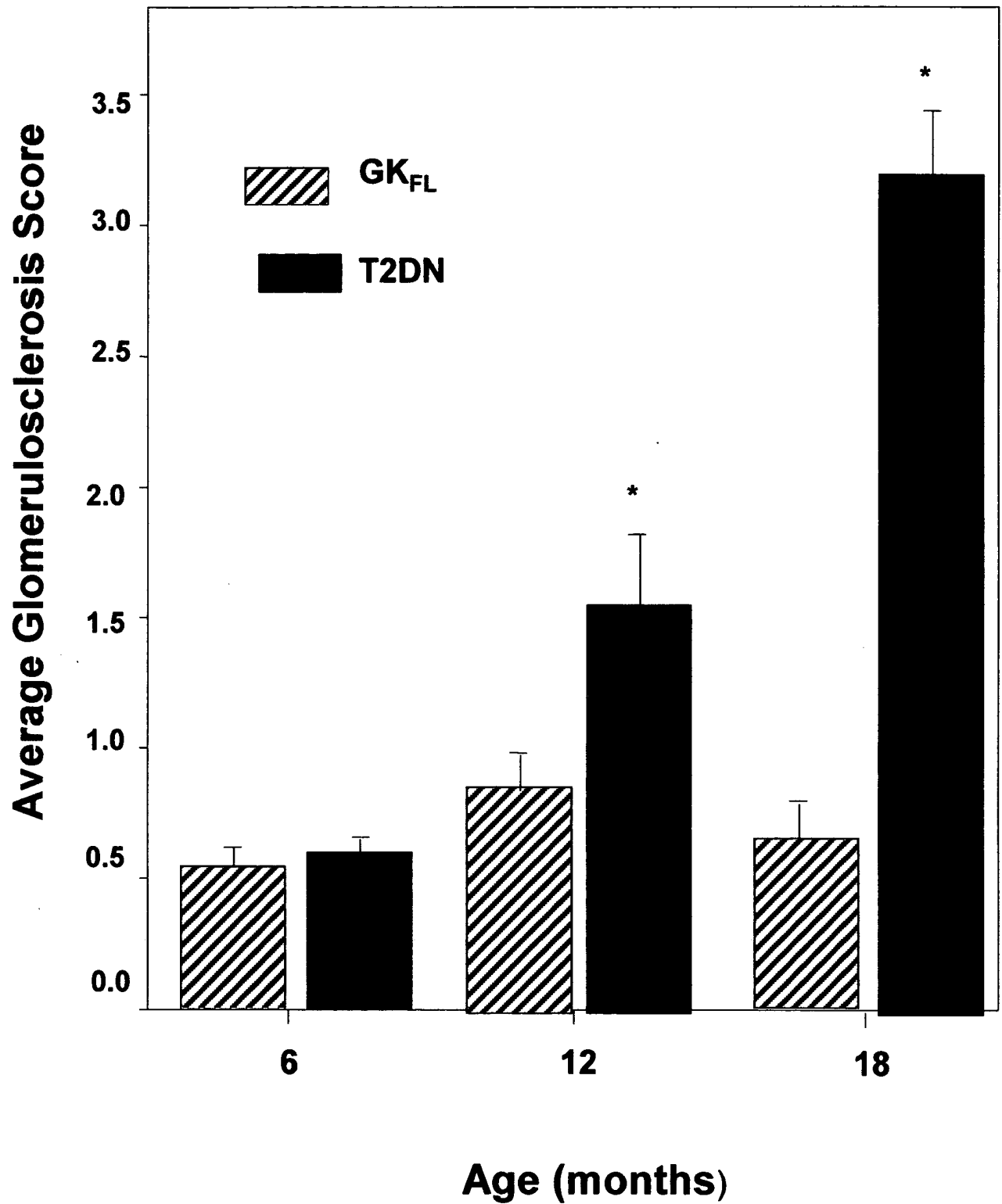

Figure 11

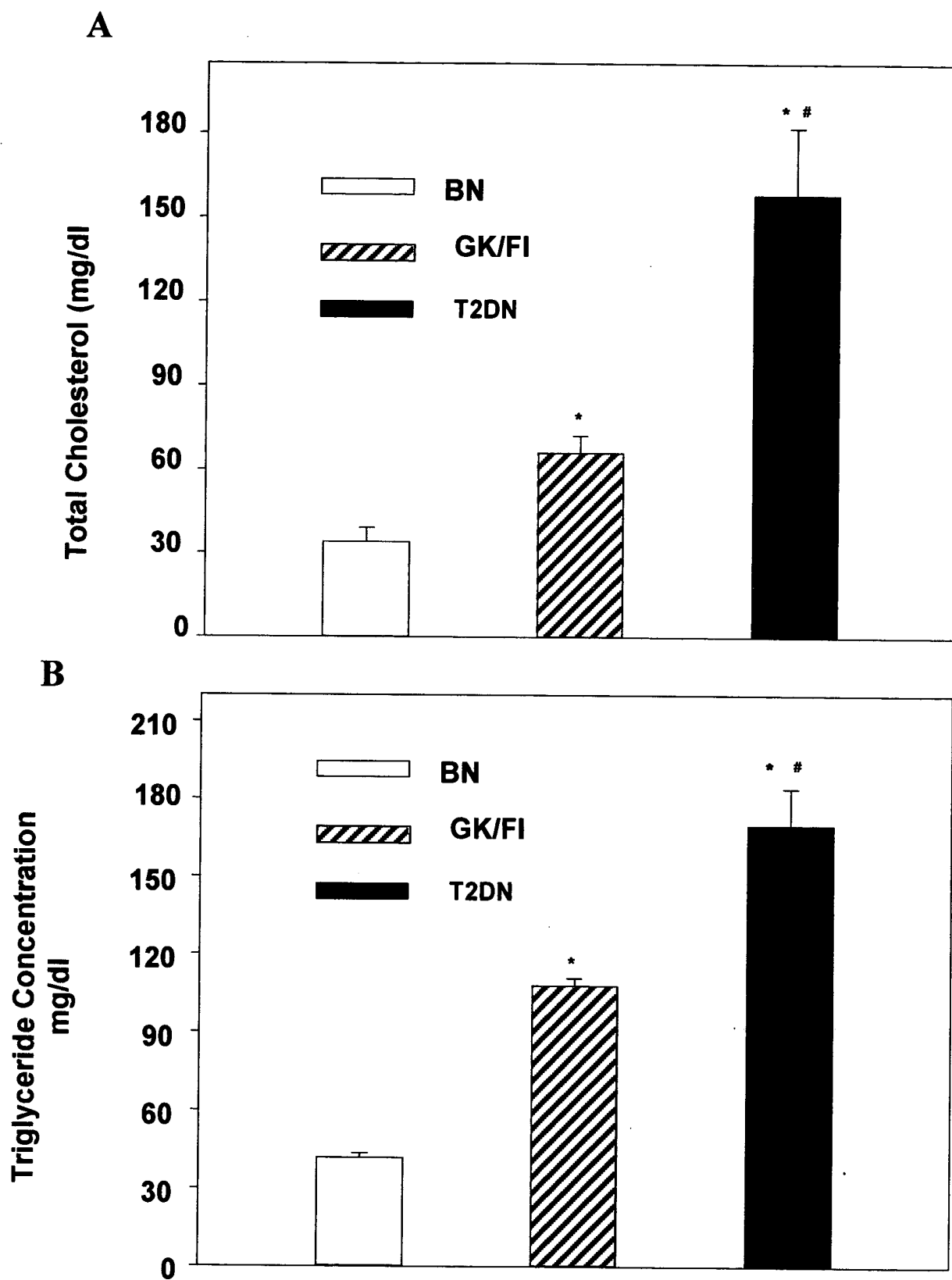

Figure 12

